

LA UNION
2/19/2026
ER TORJENTDU

MEDICALVET
LM
L
FOREFETLOCK



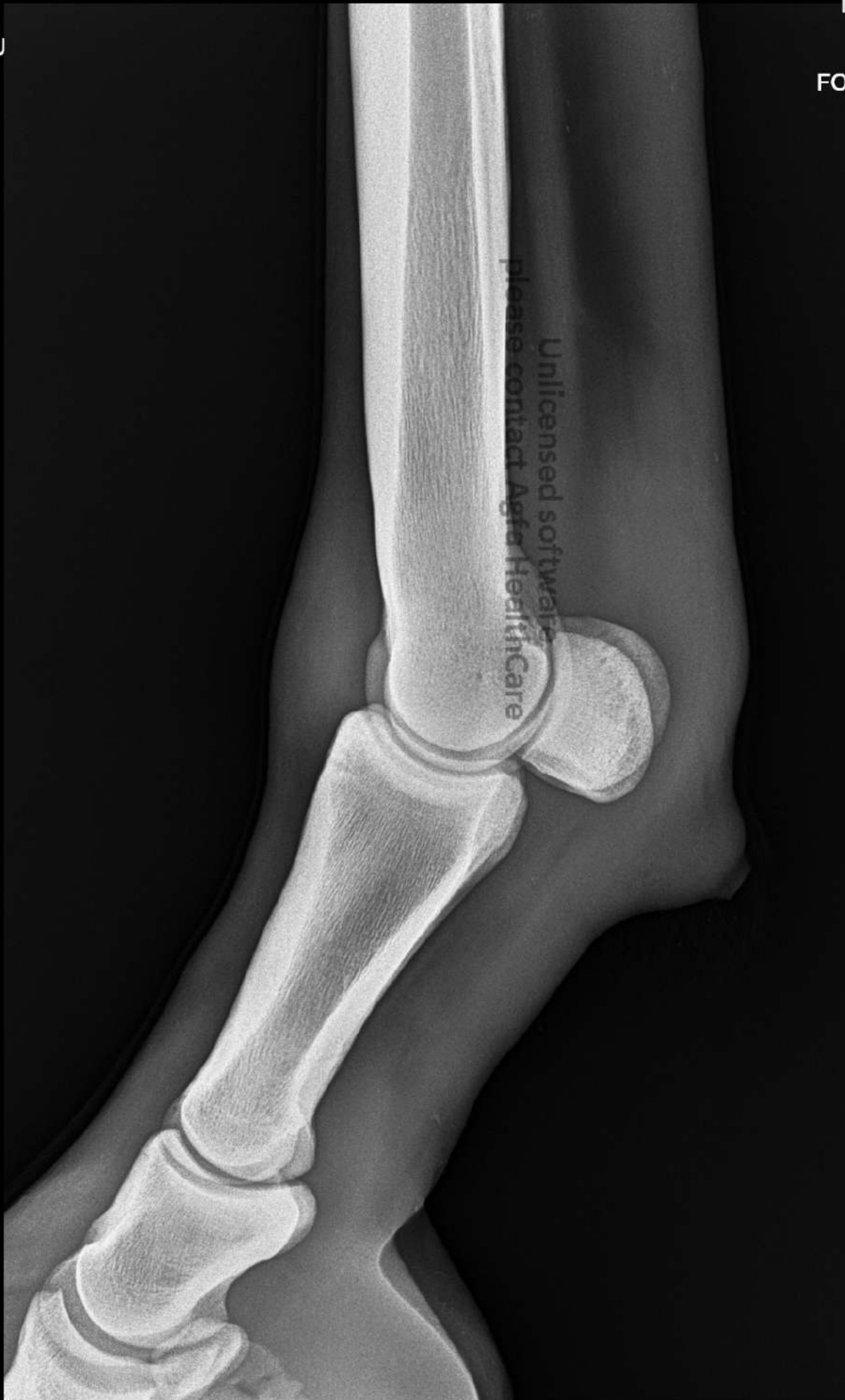

Unlicensed software
please contact Agfa HealthCare

LA UNION
2/19/2026
ER TORJENTDU

MEDICALVET
DP
L
FOREFETLOCK



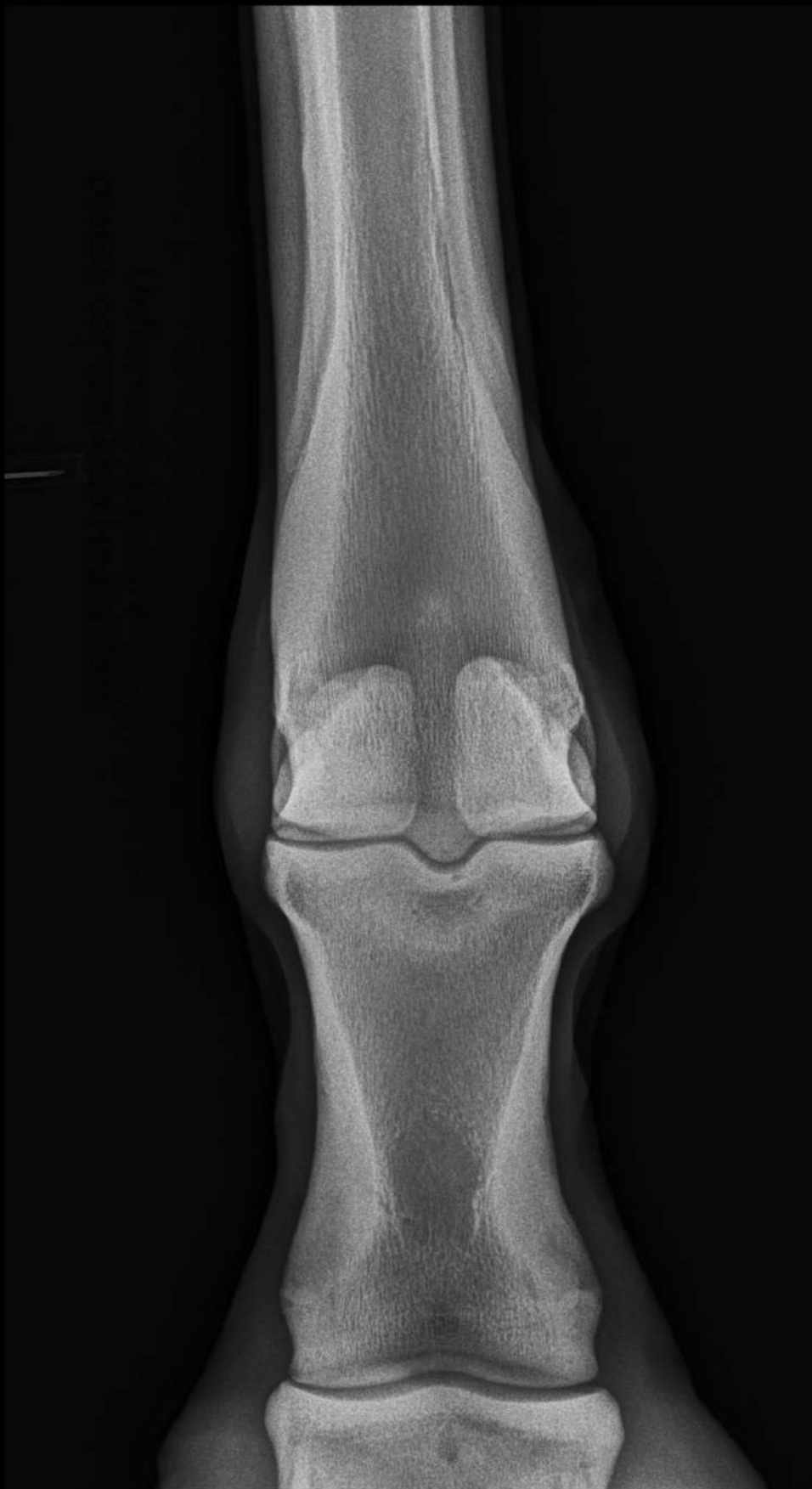

LA UNION
2/19/2026
ER TORJENTDU

MEDICALVET
DMPLO
L
FOREFETLOCK



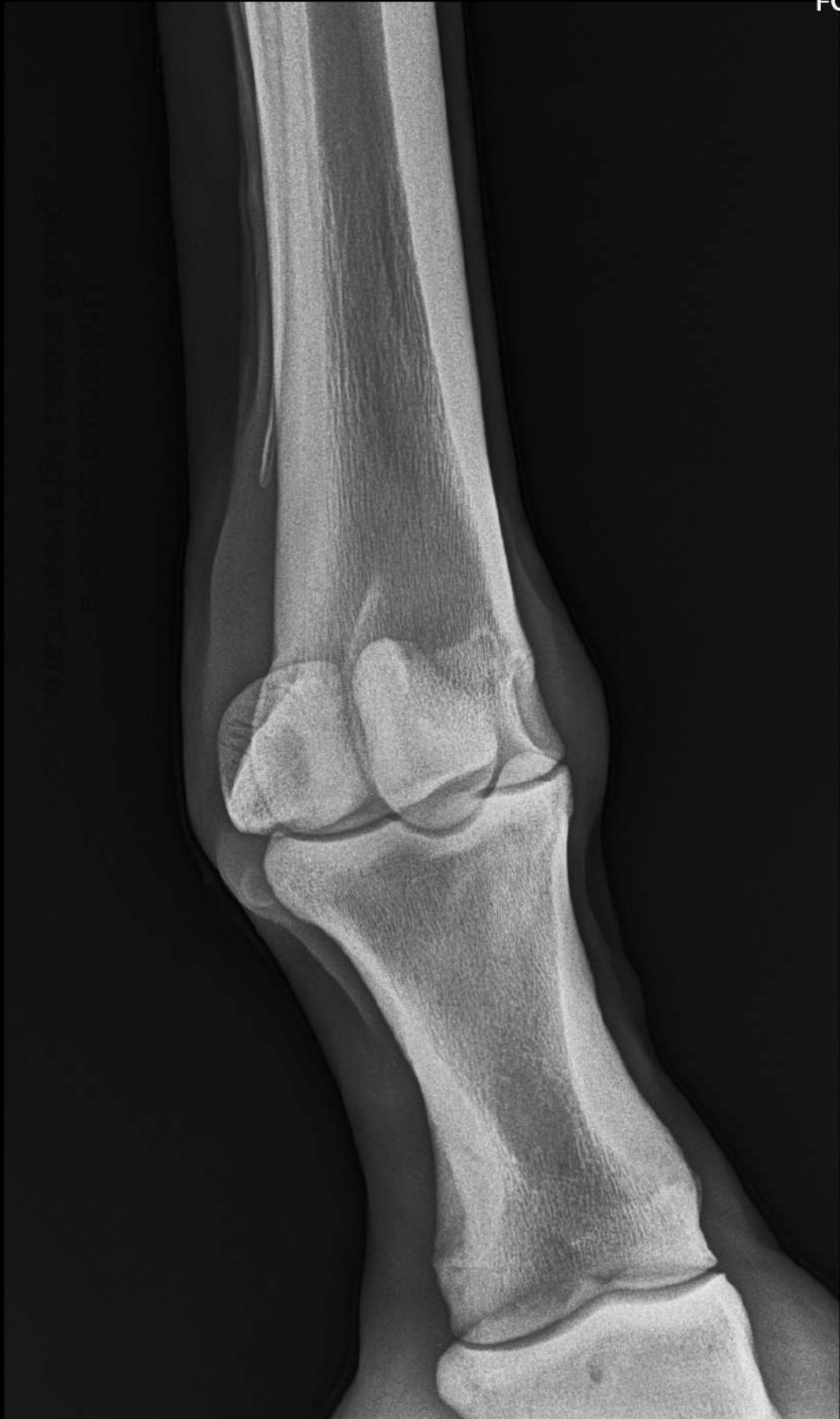

LA UNION
2/19/2026
ER TORJENTDU

MEDICALVET
DLP MO
L
FOREFETLOCK



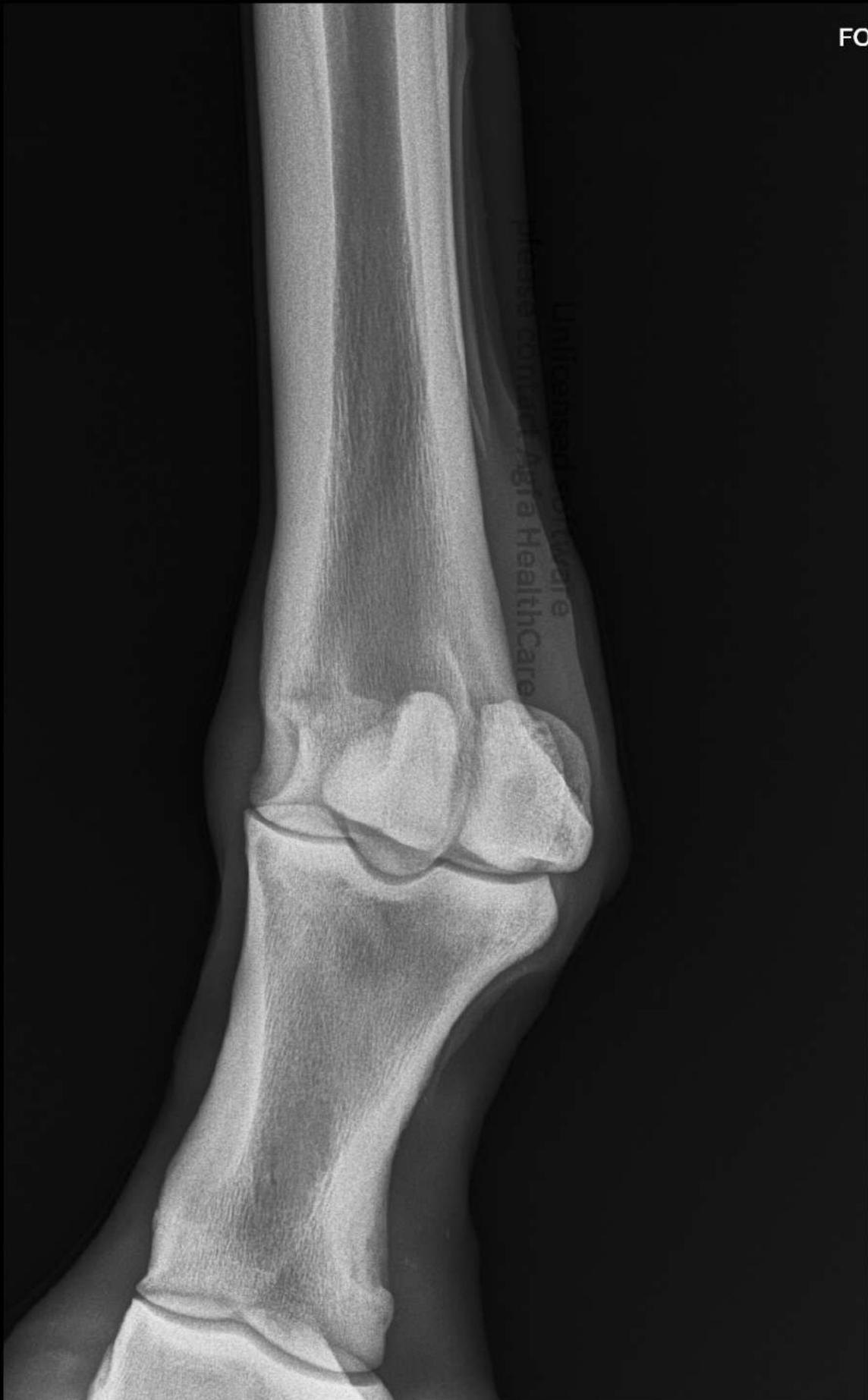

LA UNION
2/19/2026
ER TORJENTDU

MEDICALVET
DLP
MO
R
FOREFETLOCK



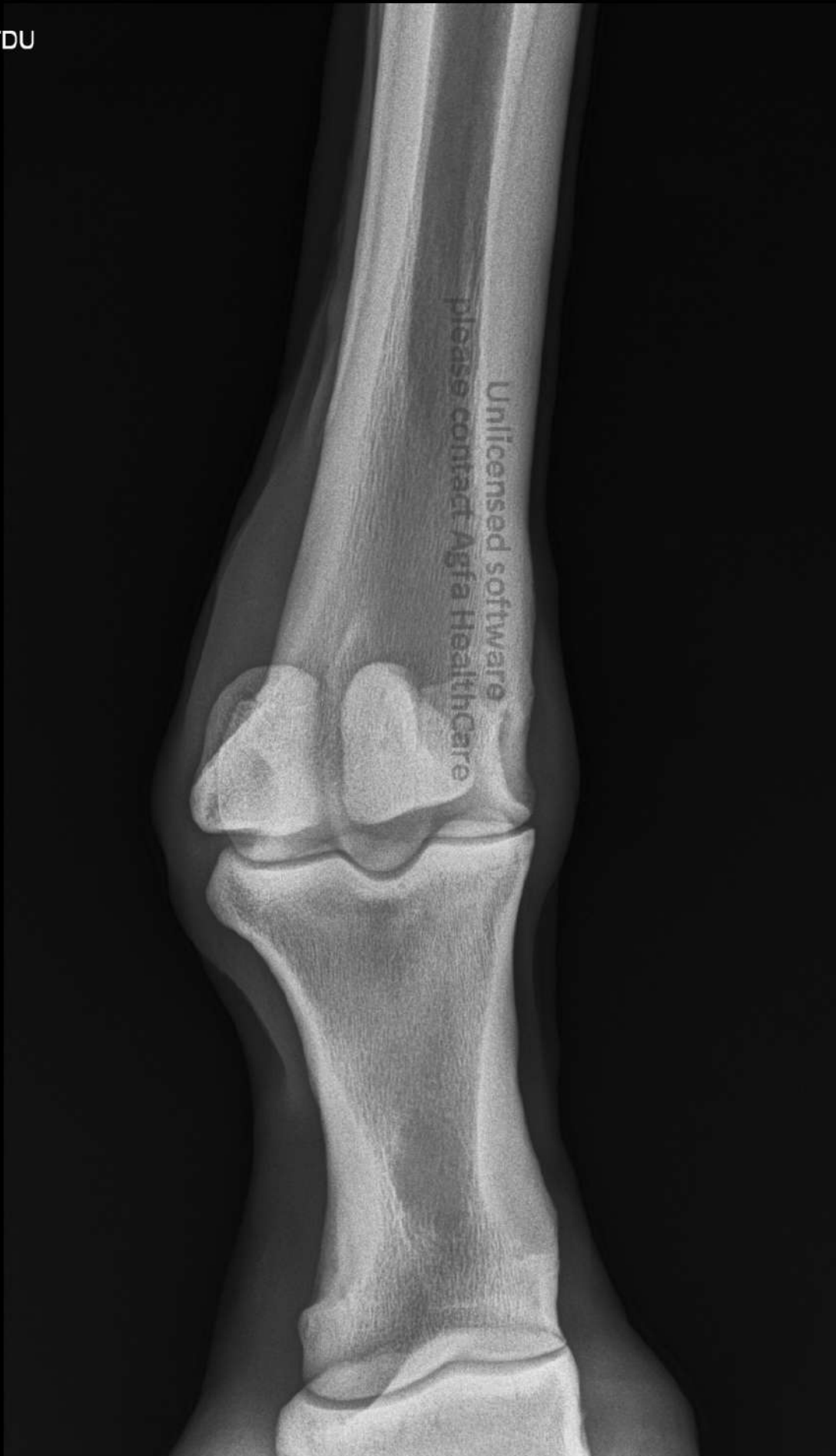

LA UNION
2/19/2026
ER TORJENTDU

MEDICALVET
DMPLO
R
FOREFETLOCK



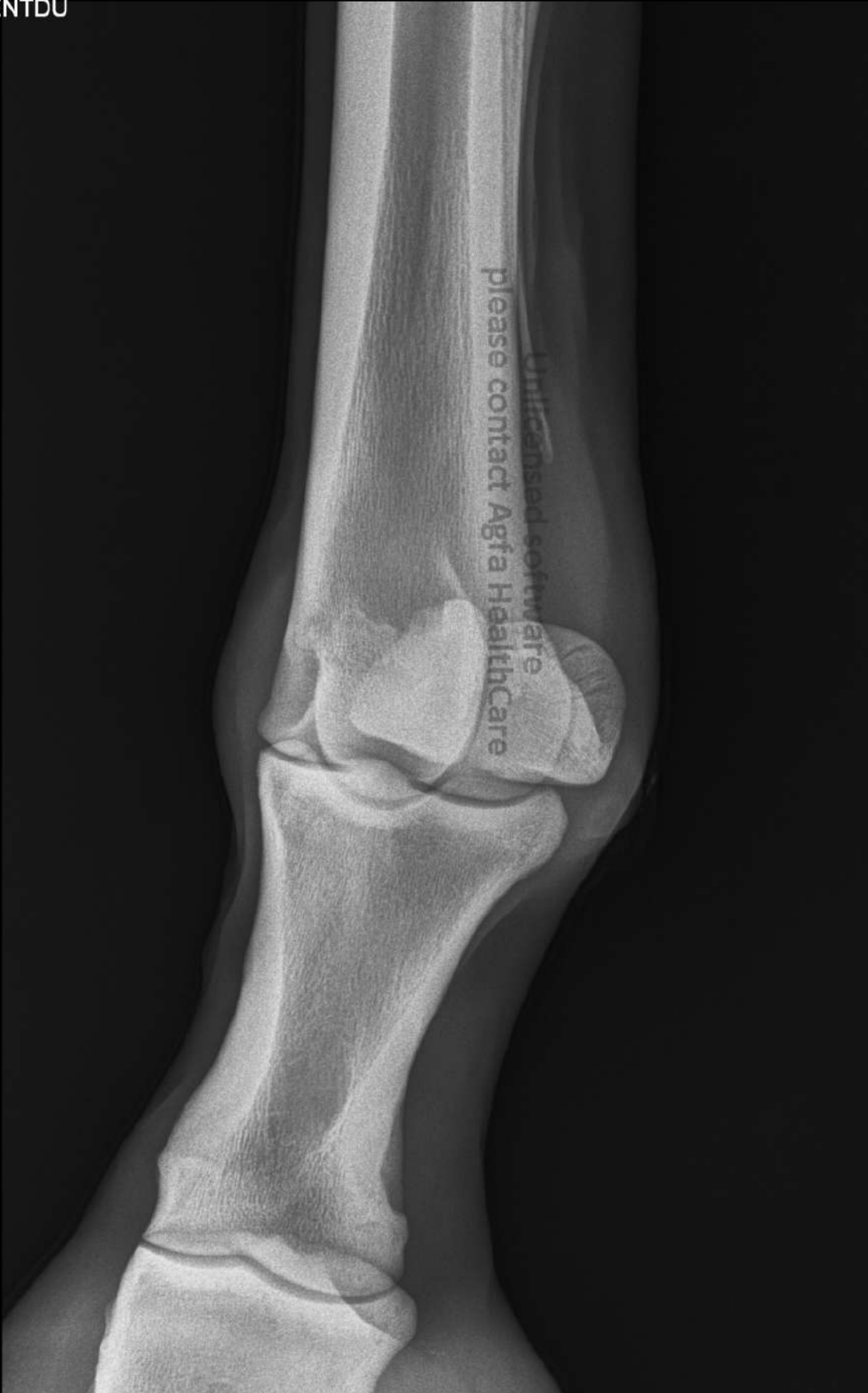

LA UNION
2/19/2026
ER TORJENTDU

MEDICALVET
LM
R
FOREFETLOCK



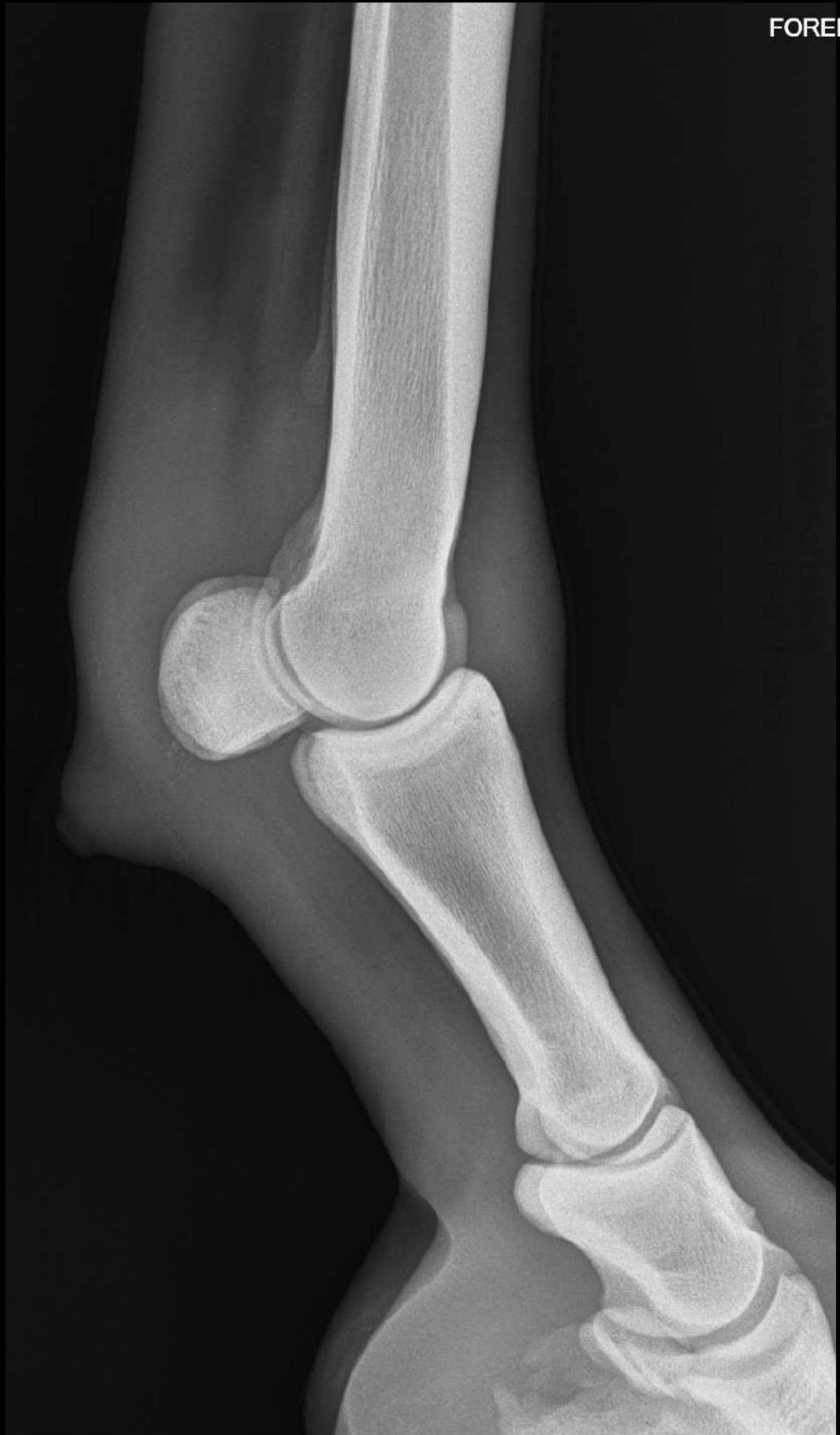

LA UNION
2/19/2026
ER TORJENTDU

MEDICALVET
LM
L
HINDFETLOCK



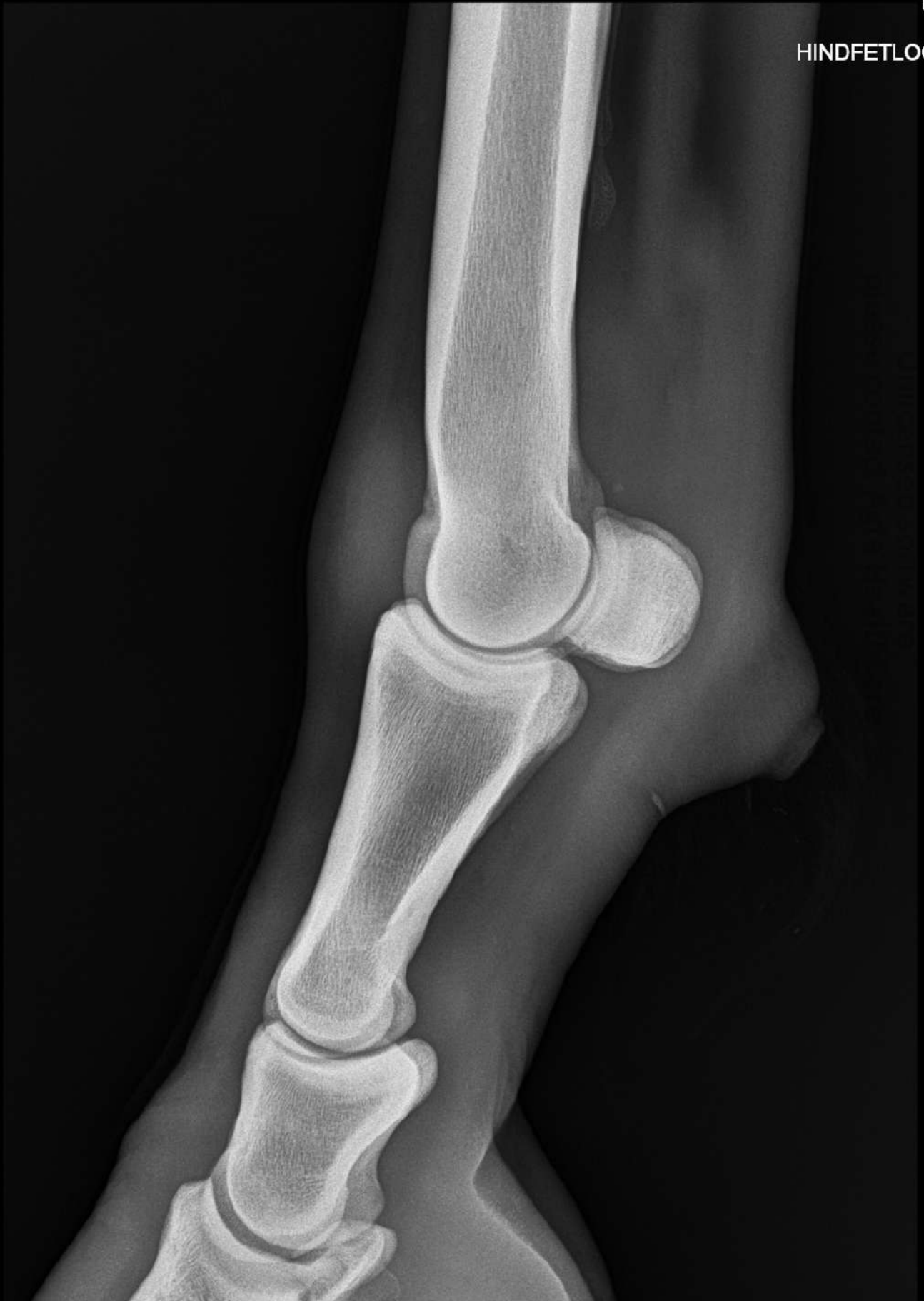

LA UNION
2/19/2026
ER TORJENTDU

MEDICALVET
DLPMO
L
HINDFETLOCK



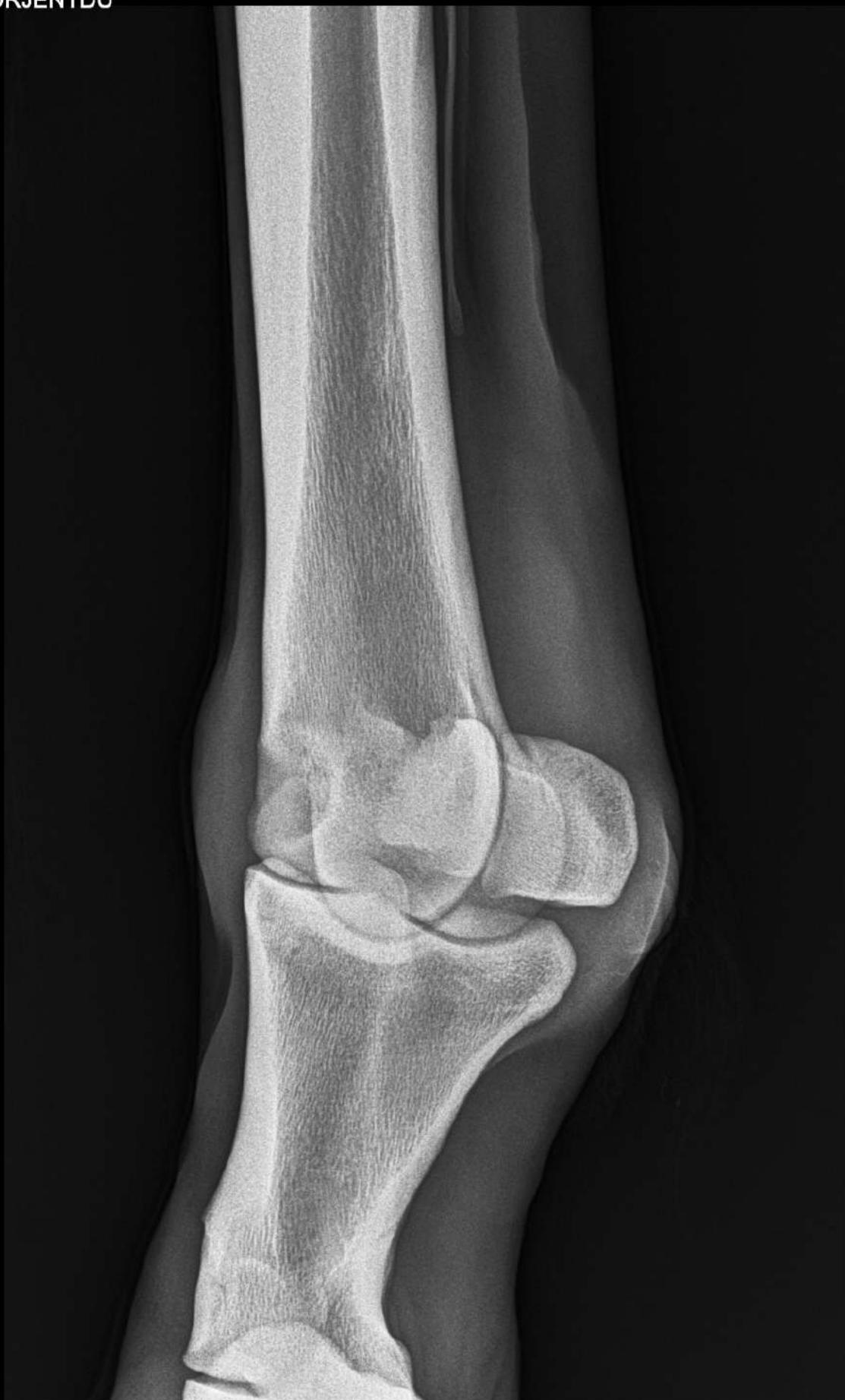

LA UNION
2/19/2026
ER TORJENTDU

MEDICALVET
DP
R
FOREFETLOCK





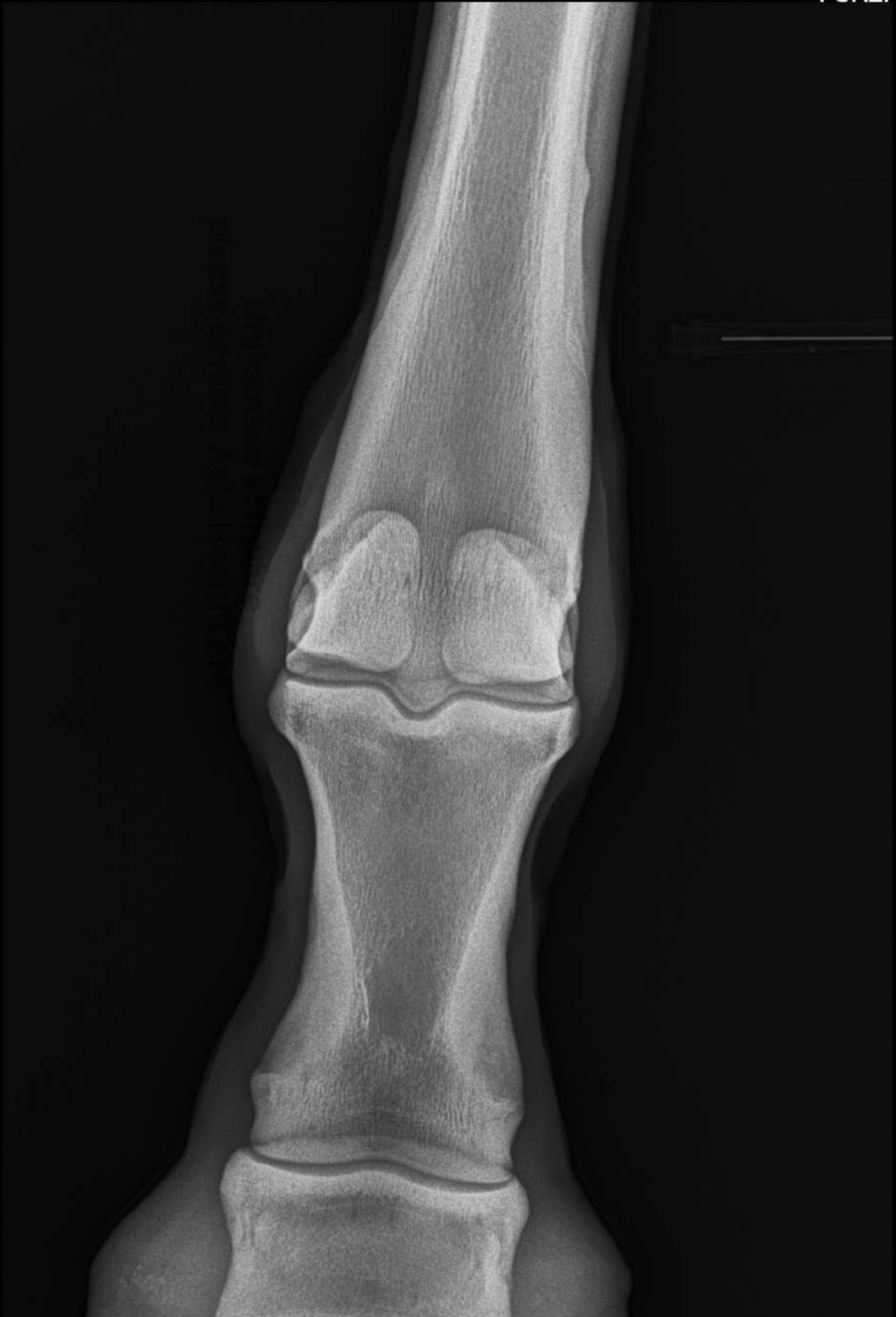

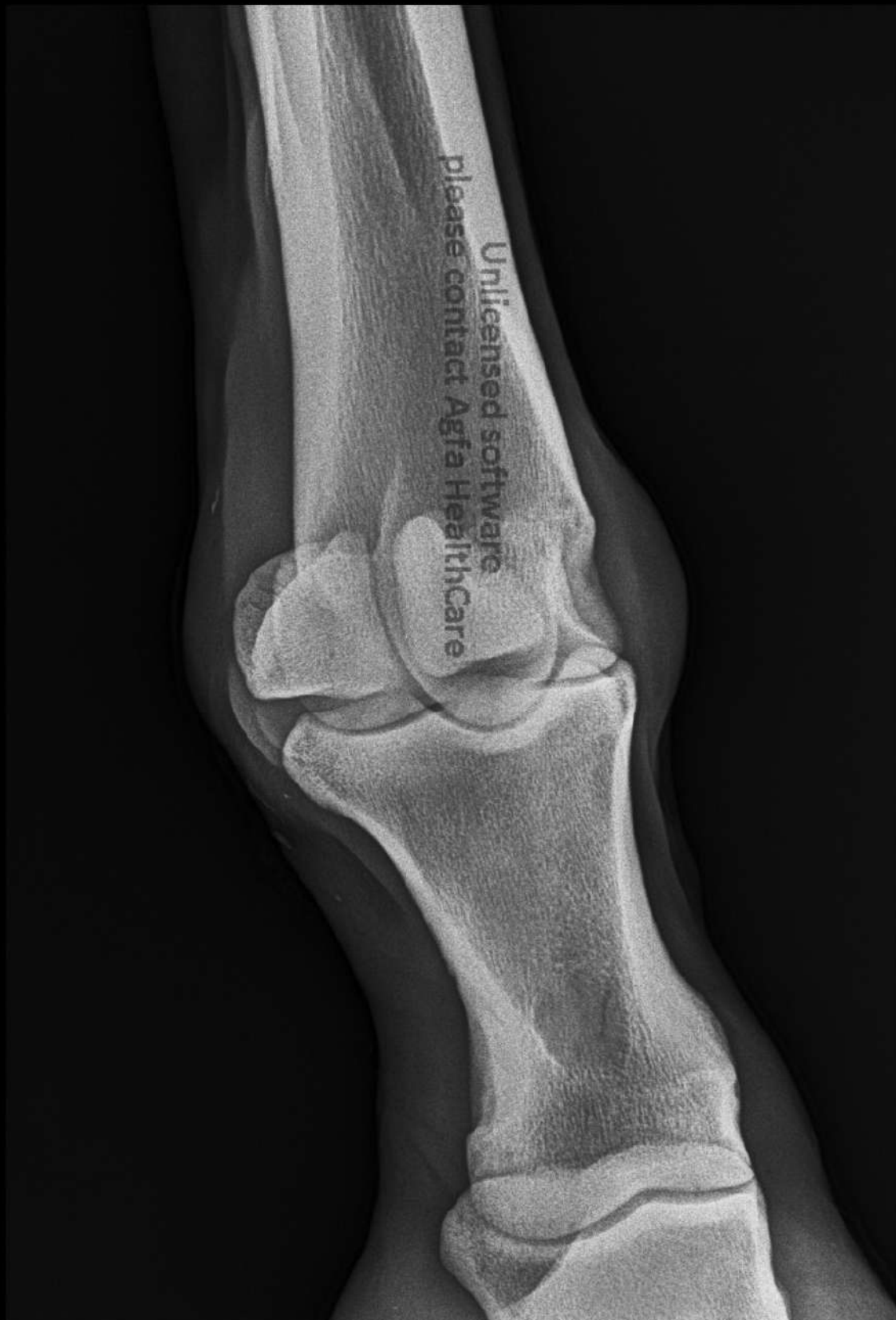

LA UNION
2/19/2026
ER TORJENTDU

MEDICALVET
LM
L
TARSUS



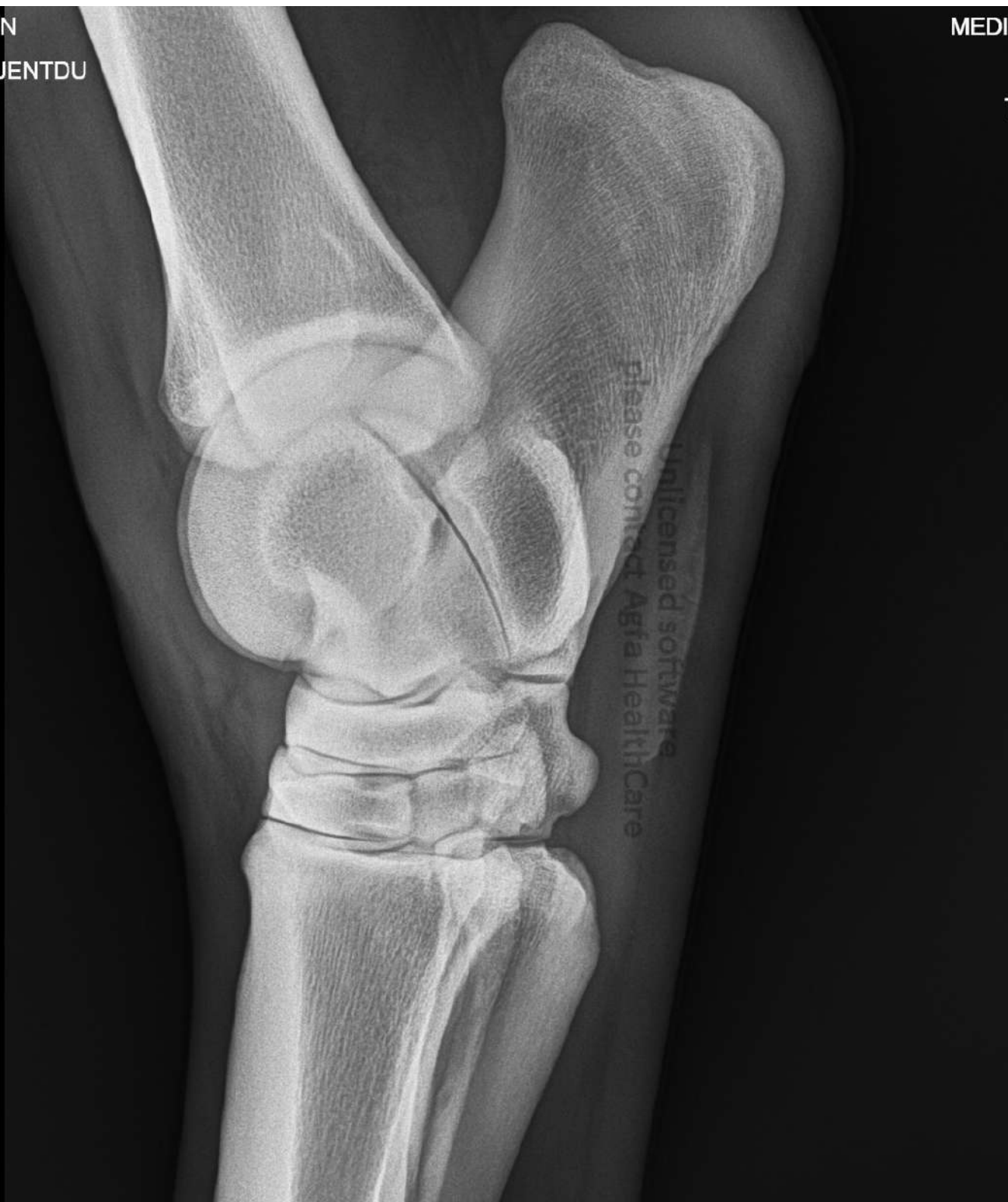

LA UNION
2/19/2026
ER TORJENTDU

MEDICALVET
DP
L
HINDFETLOCK



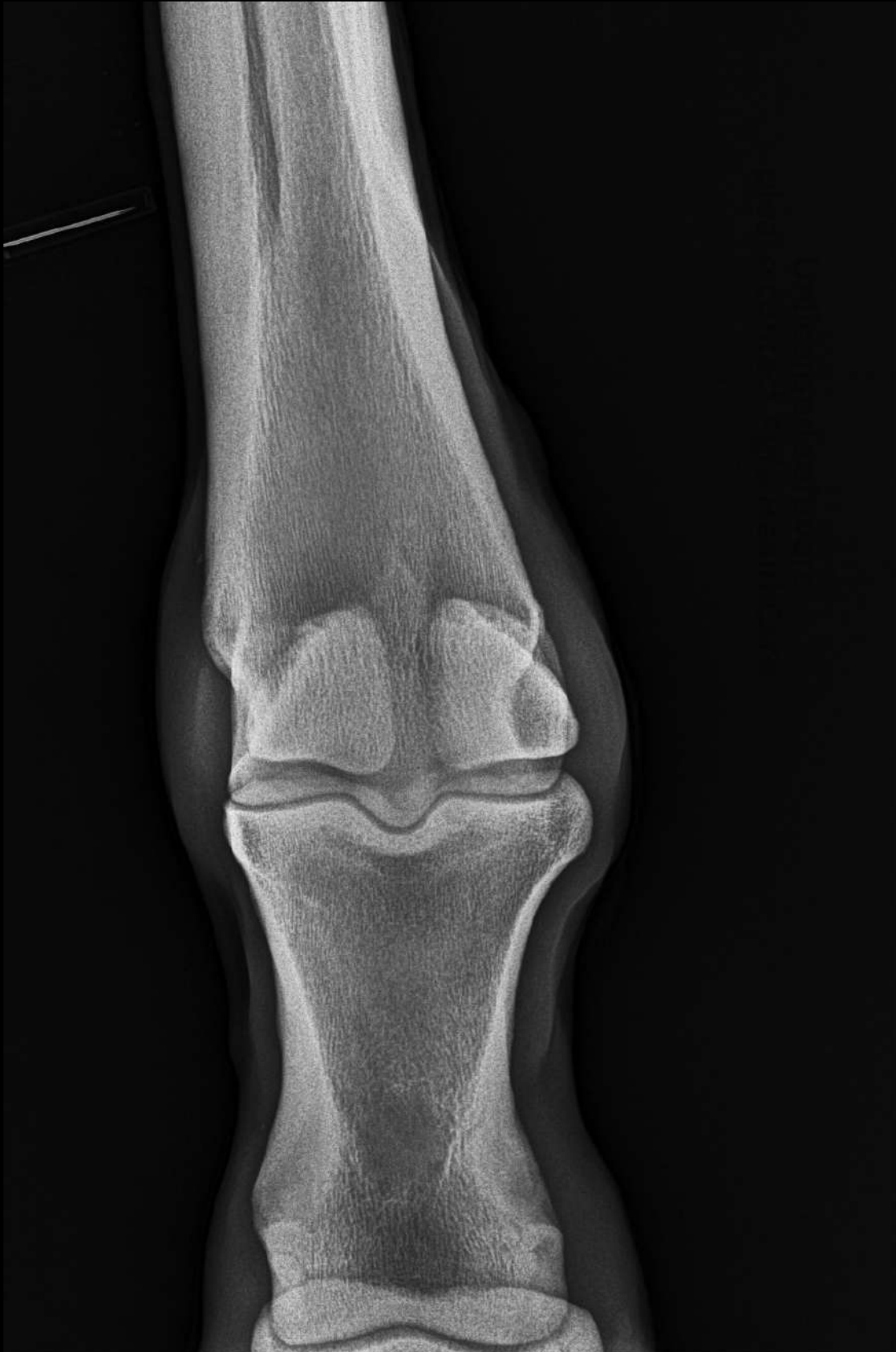

LA UNION
2/19/2026
ER TORJENTDU

MEDICALVET
DP
L
TARSUS



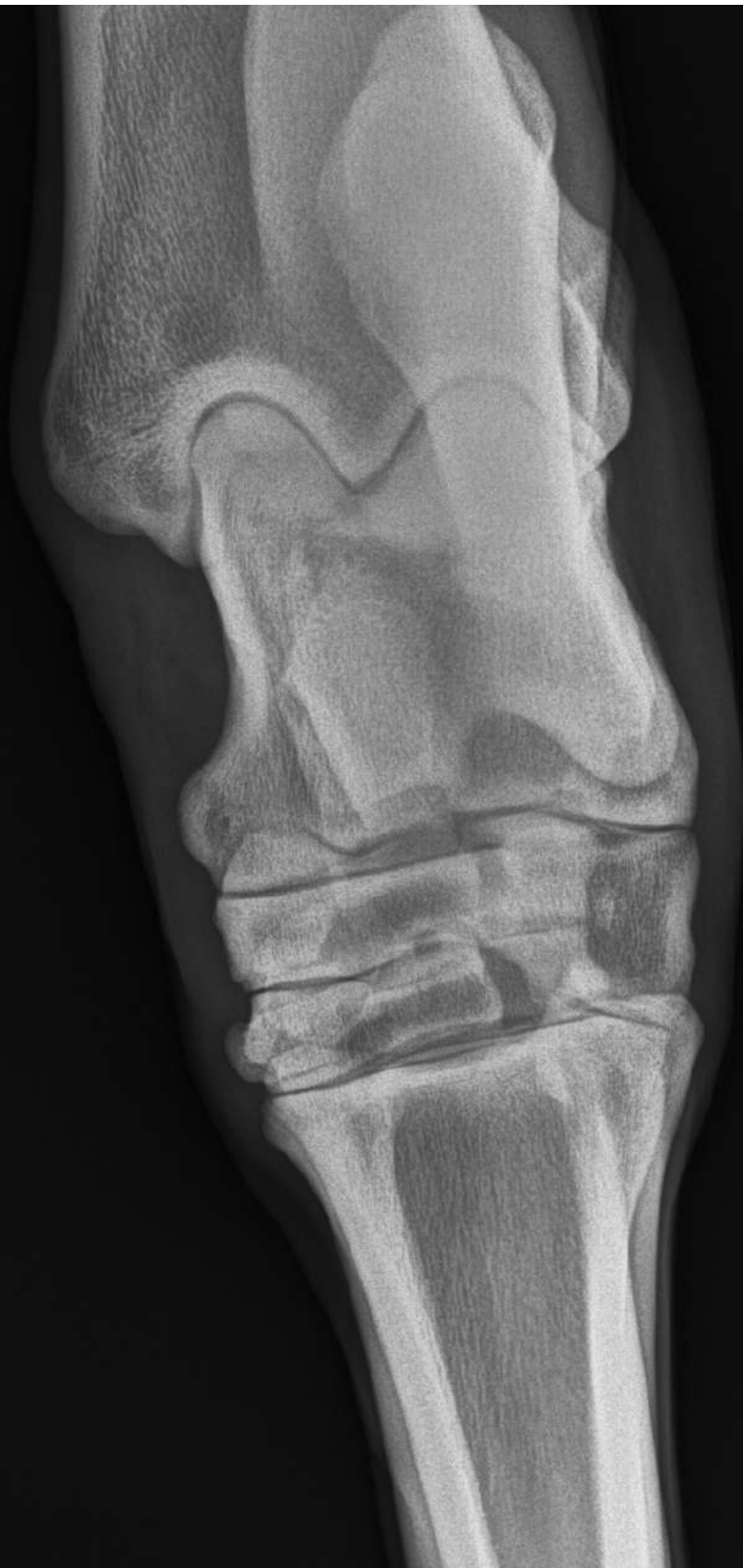

LA UNION
2/19/2026
ER TORJENTDU

MEDICALVET
DMPLO
L
TARSUS



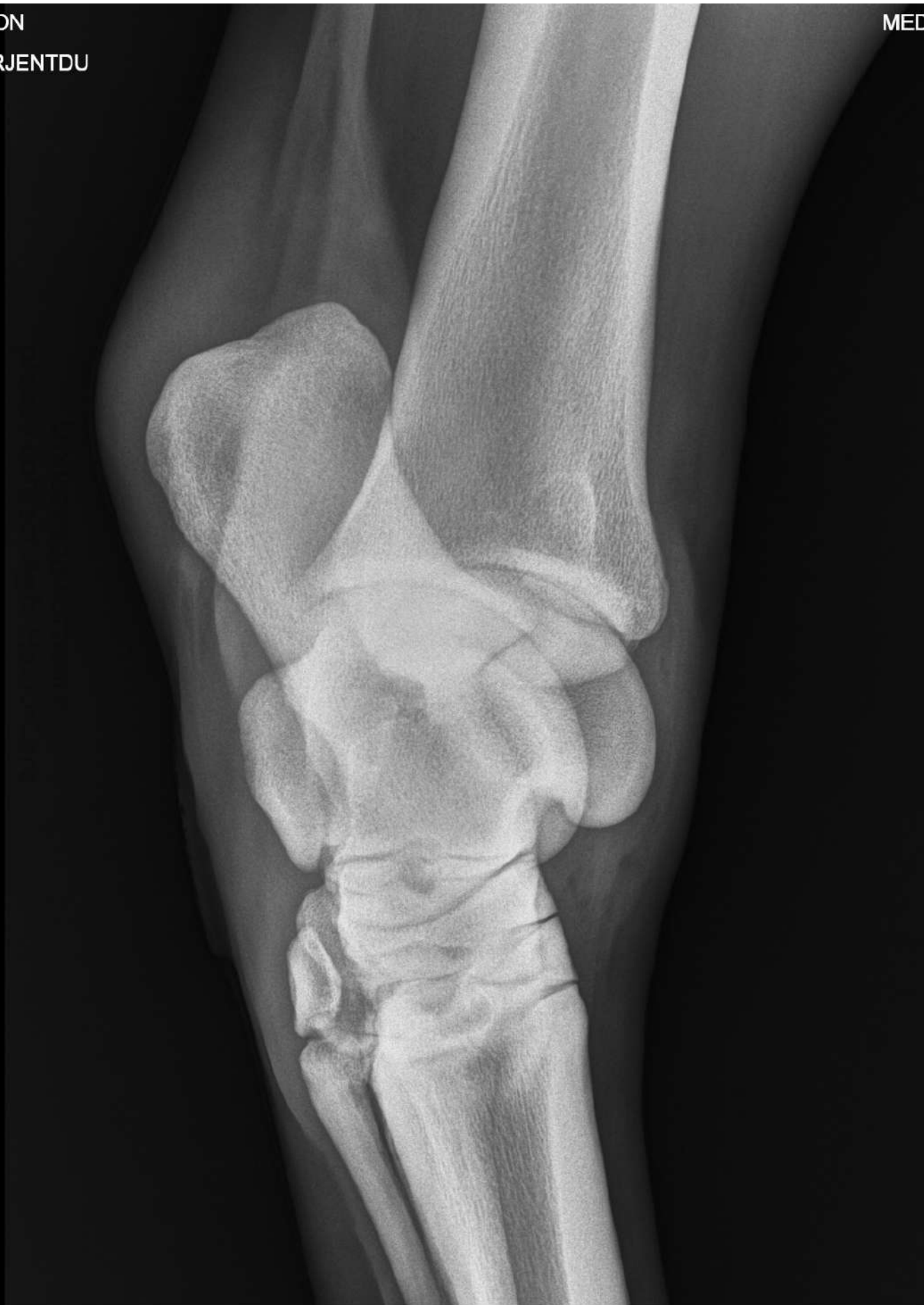

LA UNION
2/19/2026
ER TORJENTDU

MEDICALVET
DLP MO
L
TARSUS

Unlicensed software
please contact Agfa HealthCare

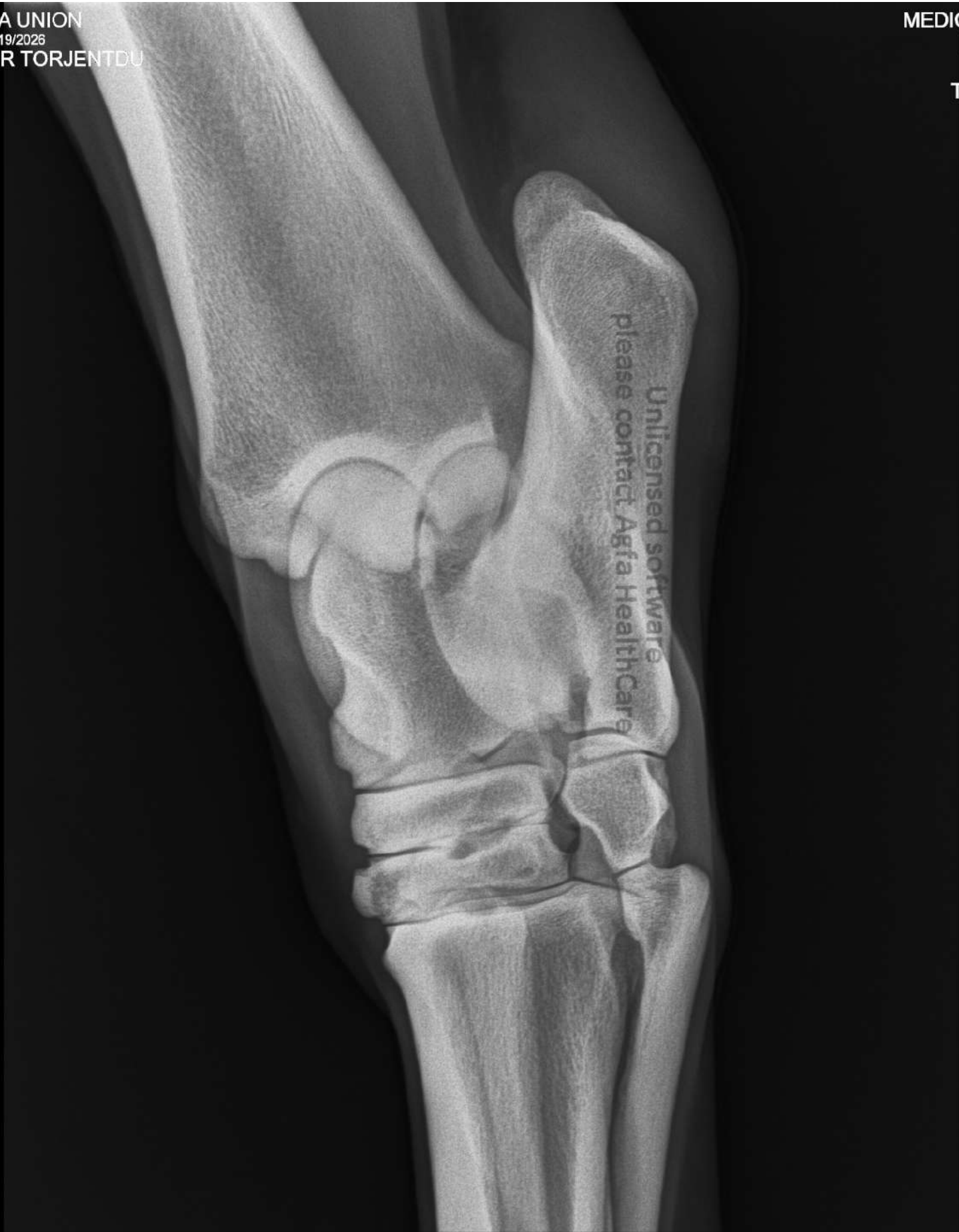

A lateral radiograph of a horse's lower leg, specifically the tarsus and distal cannon bone. The image shows the articulation of the tarsal bones and the distal end of the cannon bone. A watermark is visible across the middle of the image.

LA UNION
2/19/2026
ER TORJENTDU

MEDICALVET
DLPMO
R
HINDFETLOCK



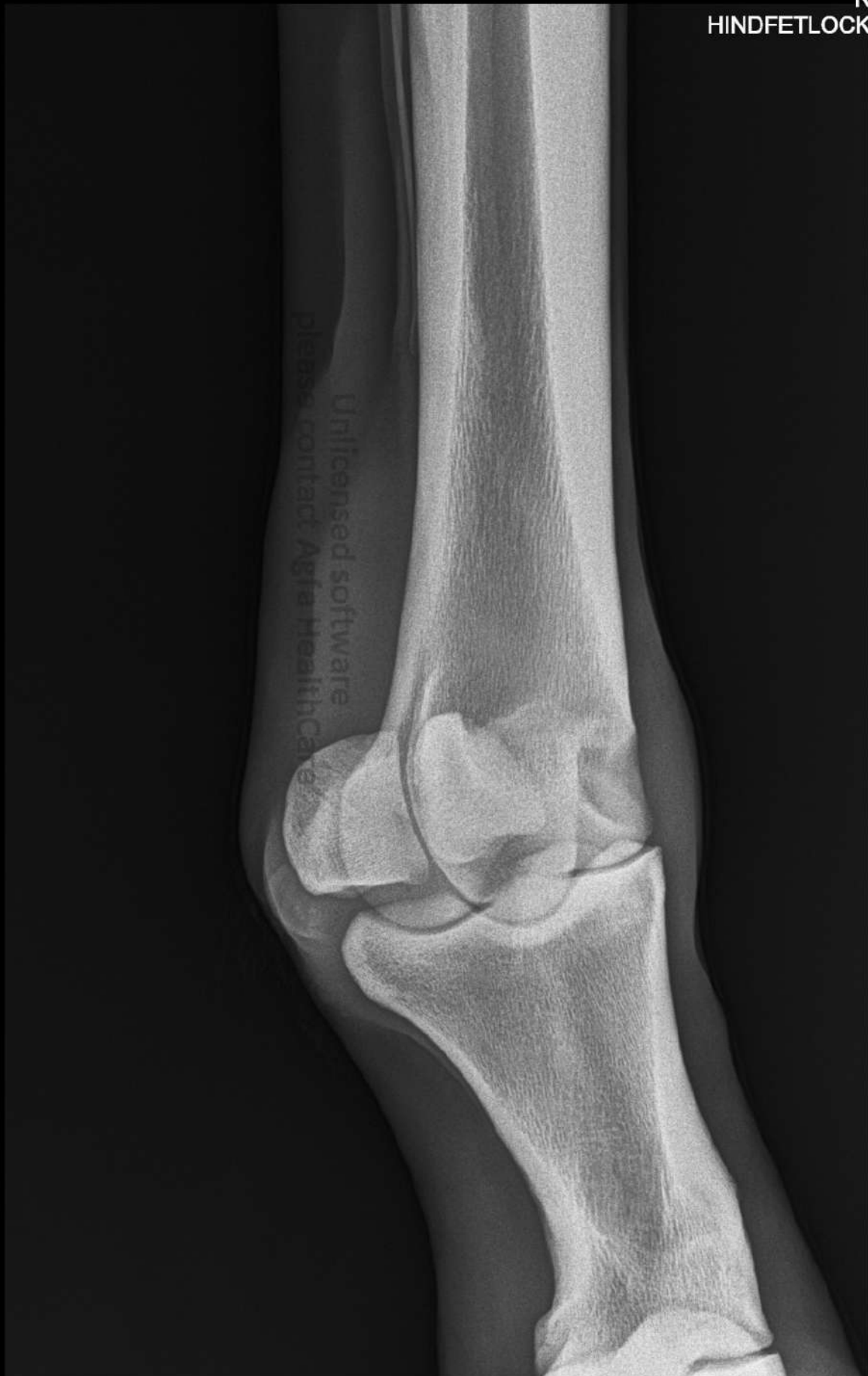

LA UNION
2/19/2026
ER TORJENTDU

MEDICALVET
DP
R
HINDFETLOCK



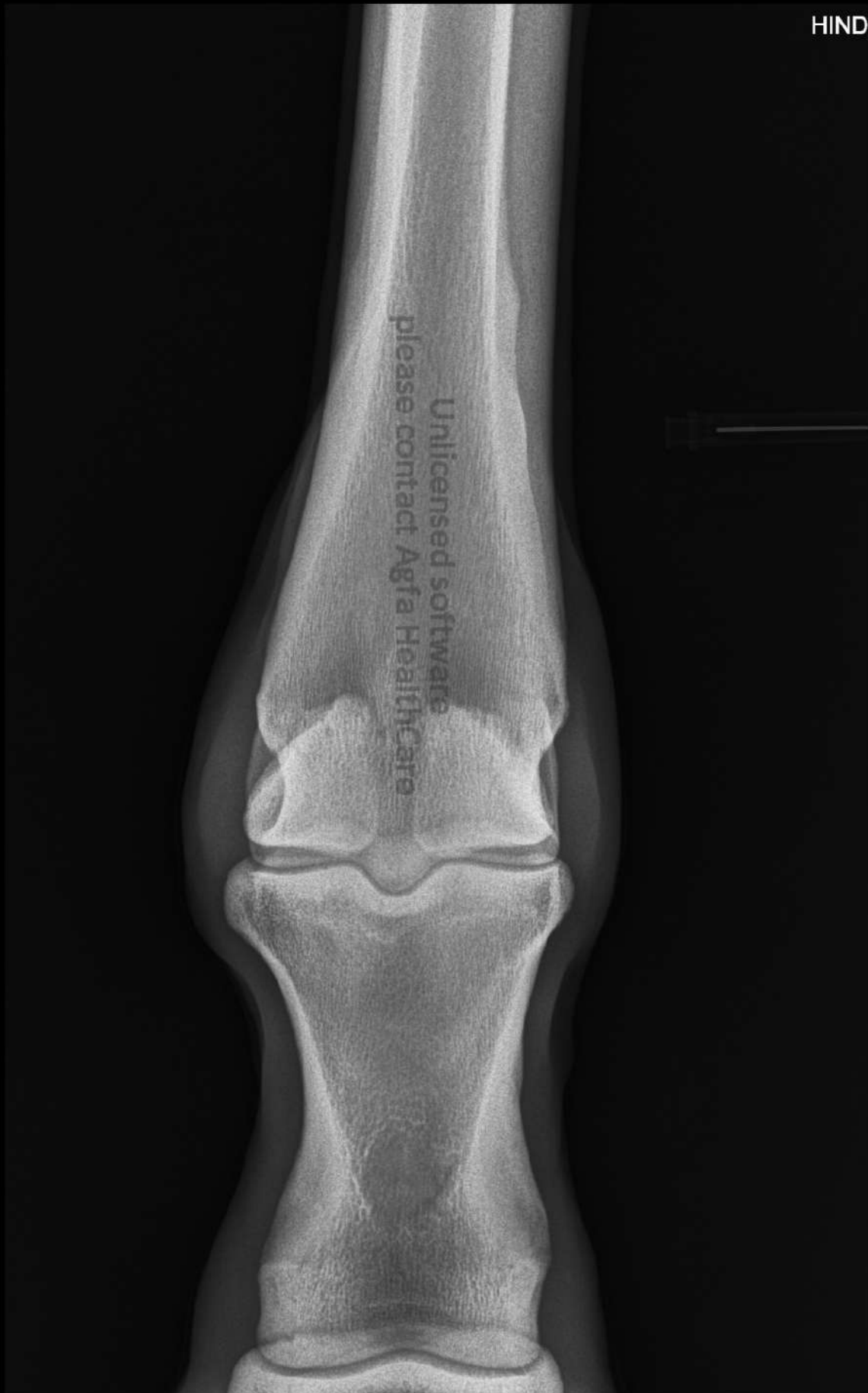

LA UNION
2/19/2026
ER TORJENTDU

MEDICALVET
LM
R
HINDFETLOCK



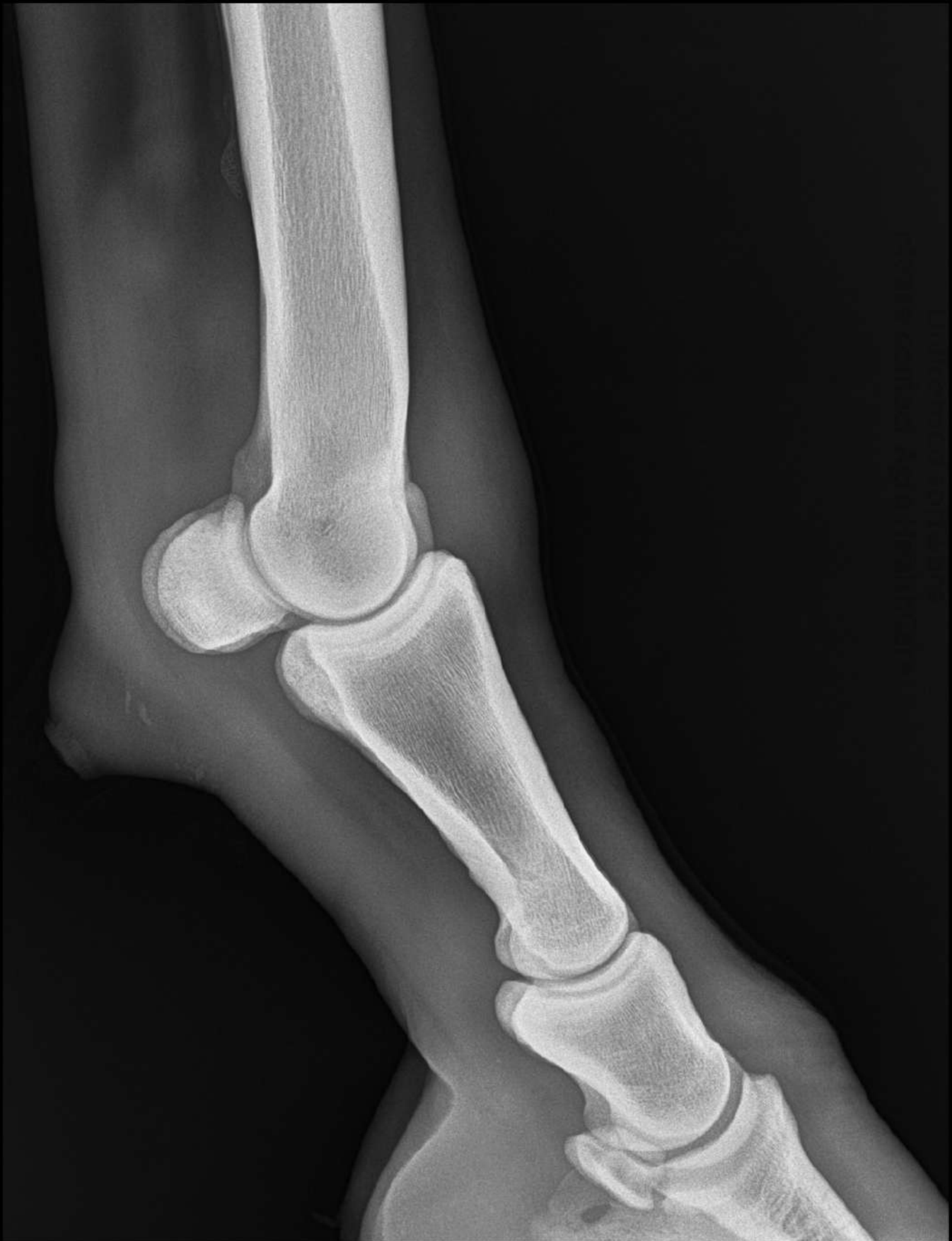

LA UNION
2/19/2026
ER TORJENTDU

MEDICALVET
LM
R
TARSUS



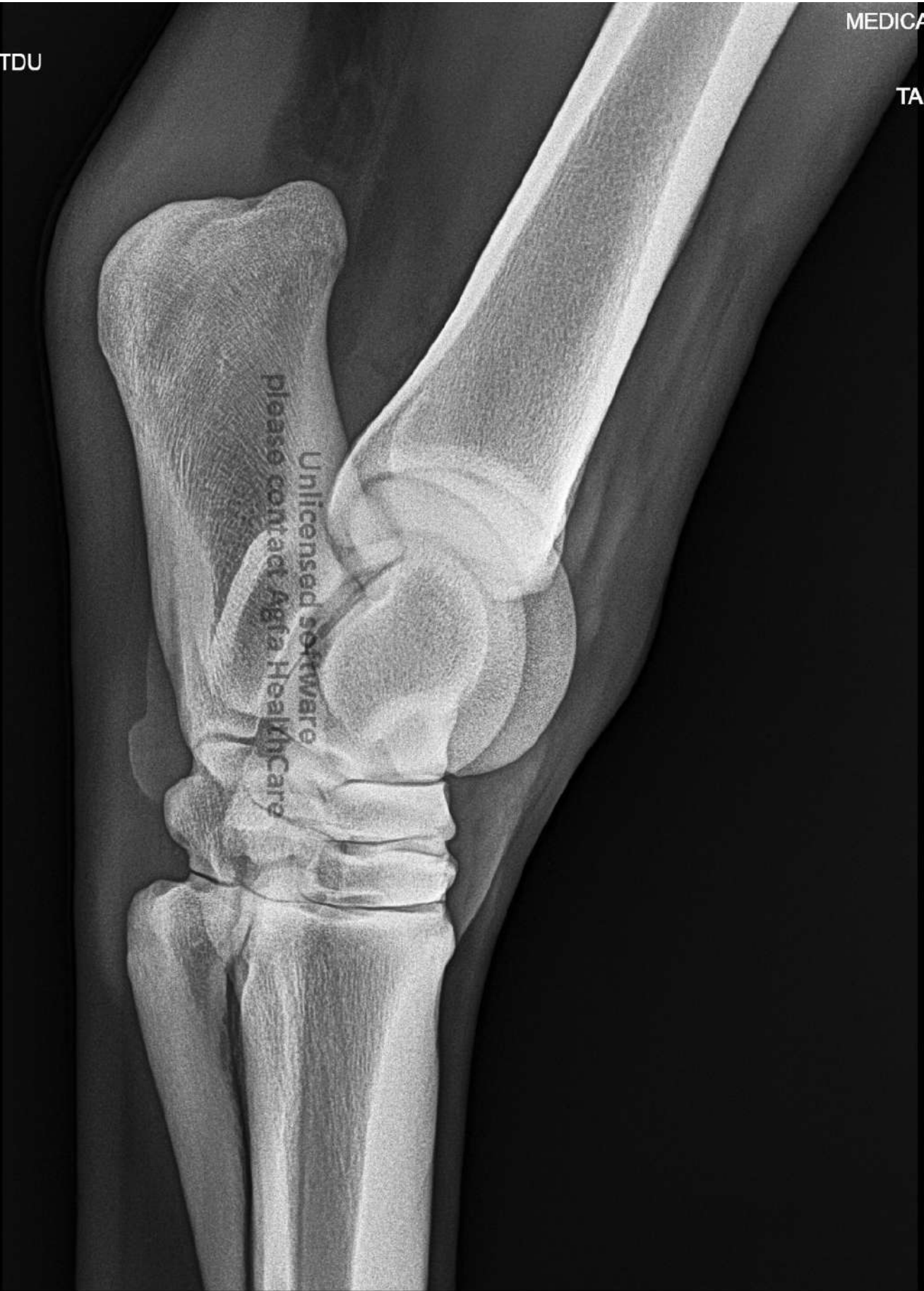

Unlicensed software
please contact Agfa HealthCare

LA UNION
2/19/2026
ER TORJENTDU

MEDICALVET
DLPMO
R
TARSUS





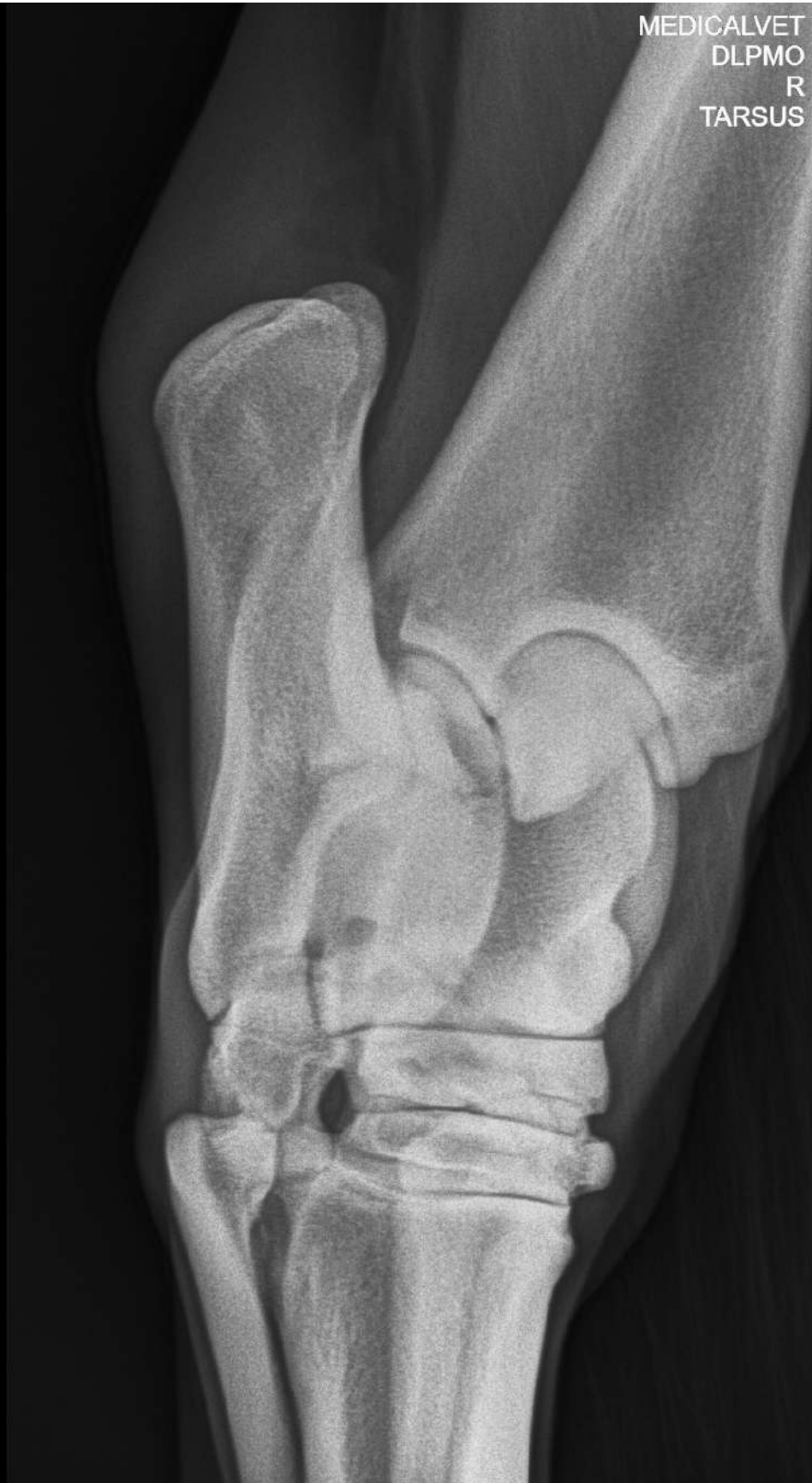

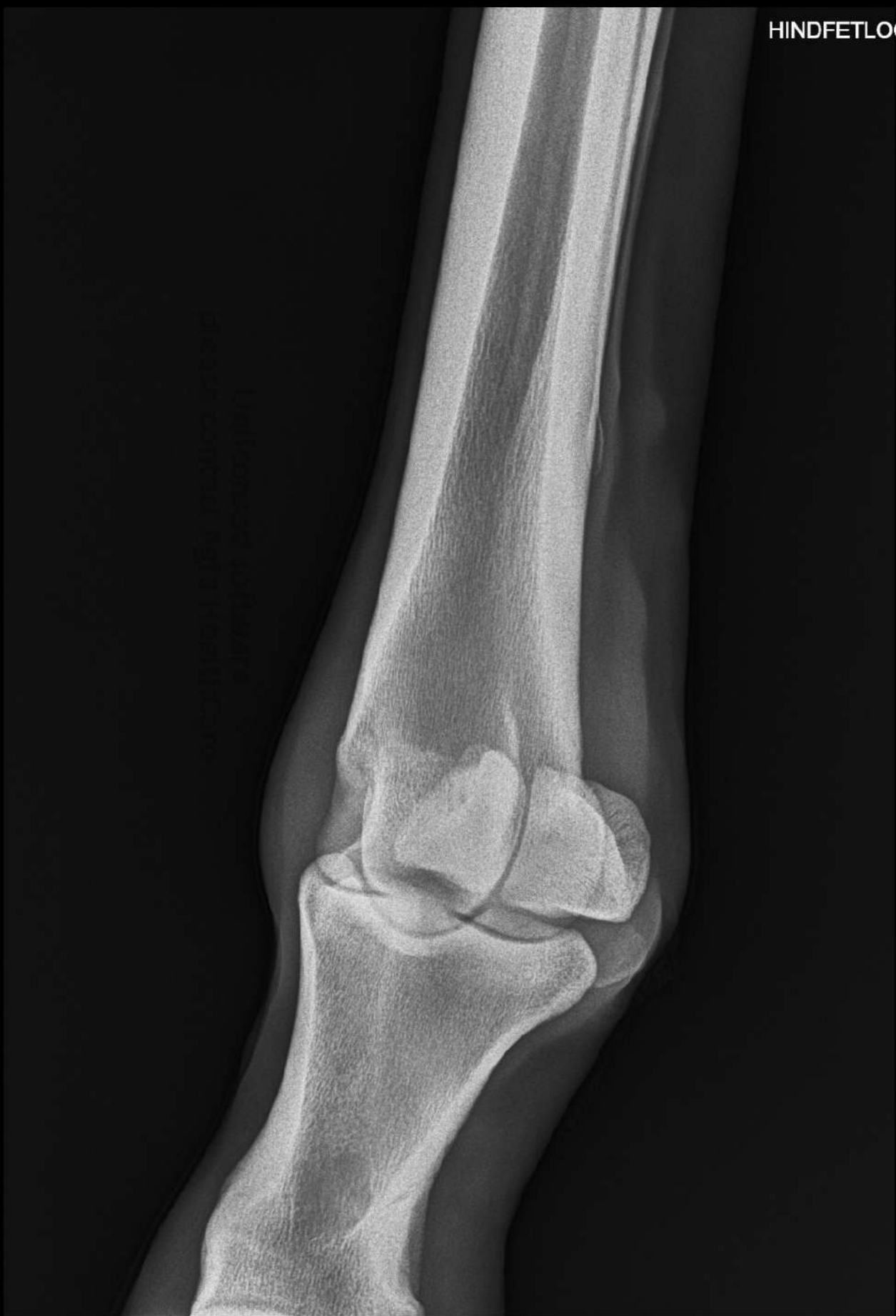

LA UNION
2/19/2026
ER TORJENTDU

MEDICALVET
DMPLO
R
TARSUS



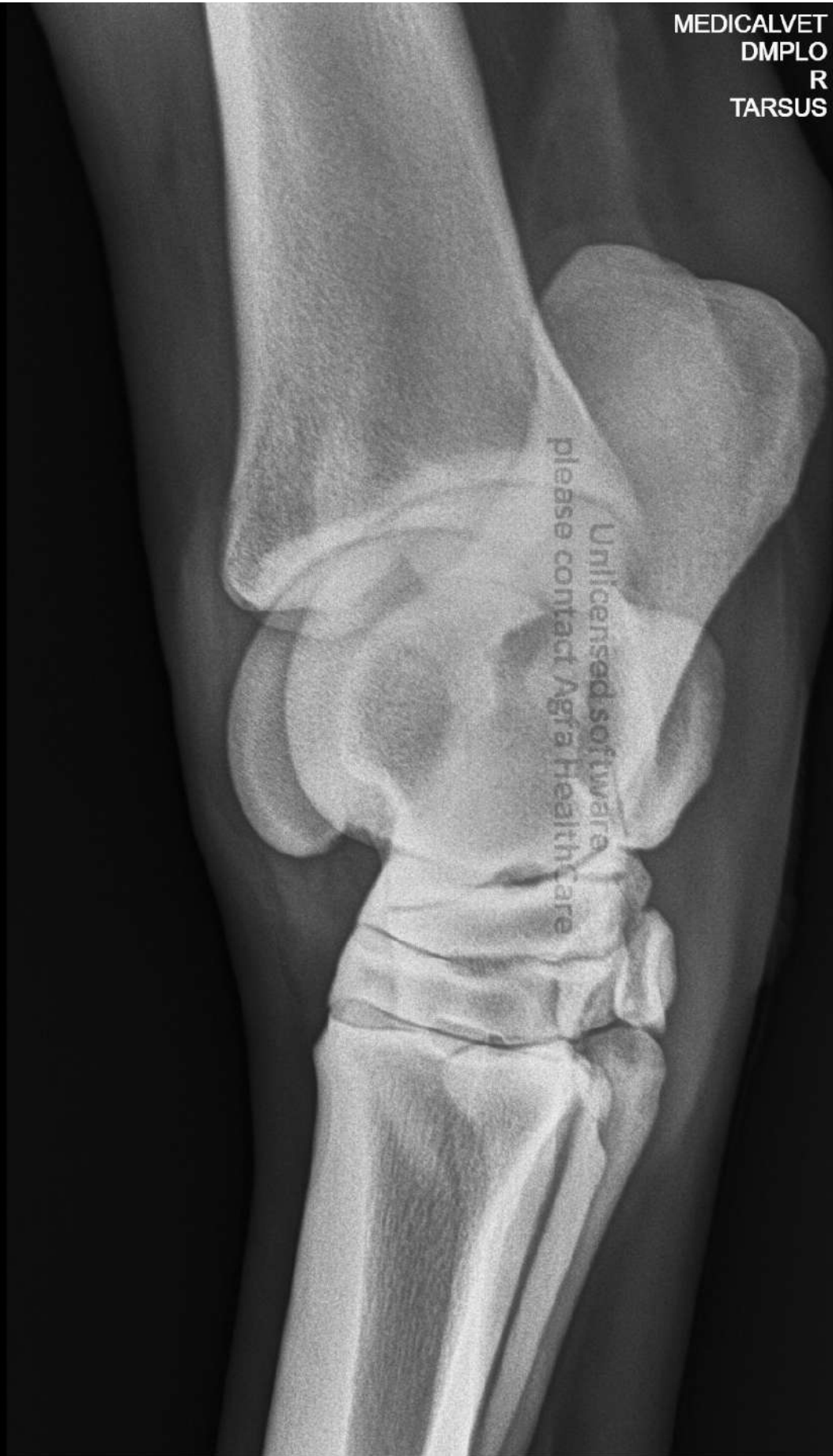

LA UNION
2/19/2026
ER TORJENTDU

MEDICALVET
DP
R
TARSUS

